# High Resolution Ultrasound in Disseminated Soft Tissue, Muscular and Glandular Cysticercosis

RASHMI M NAGARAJU<sup>1</sup>, BHIMARAO<sup>2</sup>

## Keywords: High frequency, Parasitic infection, Proptosis, Taenia solium

A 20-year-old female [Table/Fig-1] presented with diffuse nodular swellings over entire body and bilateral proptosis since 3 months. The swellings were subcutaneous, firm and mildly tender. Bilateral axial proptosis was noted. Her systemic examination was normal. Laboratory tests showed mild eosinophilia.

Ultrasound using high frequency linear probe (3 to 9MHz) of Philips IU22 unit, revealed multiple round to oval thin walled anechoic cysts of ~ 8 to 10 mm demonstrating eccentric echogenic nodule, representing scolex. These lesions were diffusely dispersed in subcutaneous tissue, superficial muscular plane of face and neck, bilateral parotid glands [Table/Fig-2], sub mandibular glands [Table/Fig-3] and thyroid gland [Table/Fig-4]. The bilateral extra-ocular muscles were involved with axial proptosis [Table/Fig-5]. Multiple lesions were noted in both breasts [Table/Fig-6], upper and lower limb muscles, anterior abdominal wall & back muscles and tongue muscles [Table/Fig-7] with longitudinal orientation of lesion along the muscle fibers. The solid abdominal organs and cardiac muscles were normal. Plain and contrast CT of brain showed no obvious evidence of neurocysticercosis.

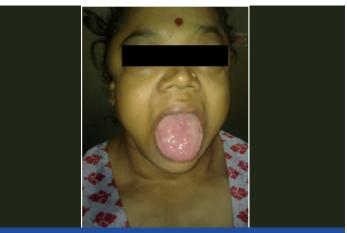

[Table/Fig-1]: Photograph of the patient showing nodular and oedematous face and neck with nodular swelling in tongue

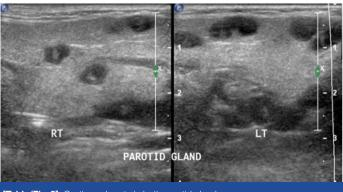

[Table/Fig-2]: Cysticercal cysts in both parotid glands

Excisional biopsy revealed encysted cysticercal larva with adjacent inflammatory exudate [Table/Fig-8]. Oral albendazole therapy with anti-inflammatory agents were commenced and follow up after 3 months showed significant decrease in the size & number of lesions with resolution of generalized oedema and tenderness.

Cysticercosis is the commonest parasitic infection of the soft tissues worldwide [1], caused by larval forms of pork tapeworm Taenia solium with humans being intermediate/definitive host [2]. Till date approximately 50 cases of disseminated cysticercosis have

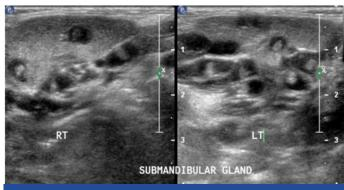

[Table/Fig-3]: Cysticercal cysts in both submandibular glands

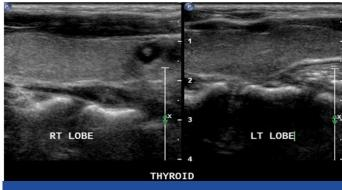

[Table/Fig-4]: Cysticercal cyst in right lobe of thyroid

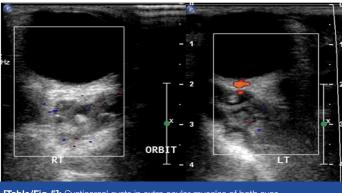

[Table/Fig-5]: Cysticercal cysts in extra ocular muscles of both eyes

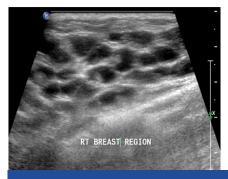

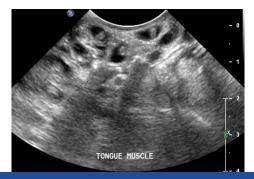

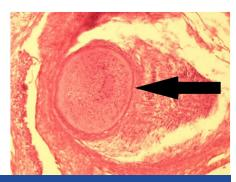

[Table/Fig-6]: Cysticercal cysts in right breast parenchyma [Table/Fig-7]: Cysticercal cysts in tongue muscles [Table/Fig-8]: Histopathology (H&E staining) showing encysted cysticercal larva with adjacent inflammation

been reported involving various organ systems [3]. Glandular [4,5] (parotid, submandibular and thyroid gland), breast [6] and tongue muscle [7] involvement is extremely rare with only few isolated case reports showing solitary lesions.

High-frequency USG is a simple non invasive modality for the characterization of such cases [8]. The common USG appearances of soft tissue cysticercosis includes intramuscular abscess with eccentrically situated typical cyst with scolex within /typical cysticercosis cyst with scolex within/irregular cyst with no scolex [8]. On MRI it is seen as cystic lesion appearing hyperintense on T2W, hypointense on T1W images with eccentric hypointense scolex [9]. Histopathology is required for confirmation, which shows portions of Cysticercus cellulosae. At times, the larval parts may not be seen in the specimen, but an inflammatory reaction with eosinophils and histiocytes may be seen [9,10].

Treatment of soft tissue cysticercosis depends on the location [1]. They can be surgically excised if solitary or associated with abscess. Antihelminthic medications such as albendazole or praziquantel are used for uncomplicated cases. These cases are followed up with USG after three weeks to look for resolution.

### **REFERENCES**

- [1] Kraft R. Cysticercosis: An emerging parasitic disease. *Am Fam Physician*. 2007;75:91-6.98
- [2] Baily GG. Cysticercosis. In: Cook GC, Zumla A, editors. Manson's Tropical Disease. 21st ed. London: WB Saunders, 2003;1584-95.
- [3] Bhalla A, Sood A, Sachdev A, Varma V. Disseminated cysticercosis: a case report and review of the literature. *J Med Case Reports*. 2008;2:137.
- [4] Goyal P, Ghosh S, Sehgal S, Mittal D, Singh S. Solitary cysticercosis of parotid gland diagnosed on FNAC. APSP J Case Rep. 2014;5(1):11.
- [5] Gupta S, Sodhani P. Clinically unsuspected thyroid involvement in cysticercosis: a case report. Acta Cytol. 2010;54(5 Suppl):8536.
- [6] Smriti A, Om Prakash T, Sujata P, Ritu B. Cysticercosis of Breast A Case Report. Pol J Pathol. 2006;57(1):53–64.
- [7] Dhar M, Ahmad S, Srivastava S, Shirazi N. Dissemniated cysticercosis: Uncommon presentation of a common disease. Ann Trop Med Public Health. 2013;6:317-20.
- [8] Deepti N, Srinath MG, Ashok K. Soft tissue cysticercosis Ultrasonographic spectrum of the disease. *Indian Journal of Radiology and Imaging*. 2011;21(1):
- [9] Jhankaria BG, Chavhan GB, Krishnan P, Jhankaria B. MRI and ultrasound in solitary muscular and soft tissue cysticercosis. Skeletal Radiol. 2005;34:722-26
- [10] Bothale KA, Mahore SD, Maimoon SA. A rare case of disseminated cysticercosis. *Trop Parasitol*. 2012;2(2):138-41.

### PARTICULARS OF CONTRIBUTORS:

- 1. Assistant Professor, Department of Radiodiagnosis, P K Das Institute of Medical Sciences, Palakkad, Kerala, India.
- 2. Senior Resident, Department of Radiodiagnosis, P K Das Institute of Medical Sciences, Palakkad, Kerala, India.

# NAME, ADDRESS, E-MAIL ID OF THE CORRESPONDING AUTHOR:

Dr. Rashmi M Nagaraju,

Nagambika Nilaya, No 86, Shivapura, Srirampura Post, Manandavadi Road, Mysore- 570008, Karnataka, India. E-mail : rashmi83nagaraj@gmail.com

FINANCIAL OR OTHER COMPETING INTERESTS: None.

Date of Submission: Mar 20, 2015
Date of Peer Review: Aug 12, 2015
Date of Acceptance: Sep 16, 2015

Date of Publishing: Dec 01, 2015